eye_cornea



eye_fovea_macula_sliced



eye_iris



eye_lacrimal_gland



eye_layers



eye_lens



eye_muscles



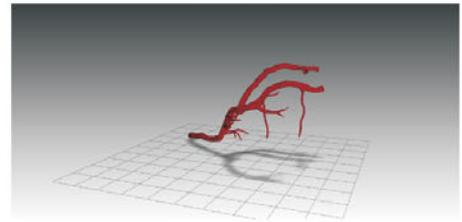

eye_ophthalmic_arteries



eye_ophthalmic_veins



eye_optic_nerve



eye_ora_serrata



eye_retina



eye_retina_slice1



eye_retina_slice2



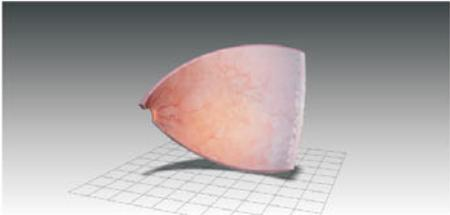

eye_retina_slice3



eye_retina_slice4



eye_retinal_arteries



eye_retinal_veins



eye_rods_cones



eye_sclera



eye_sclera_slice1



eye_sclera_slice2



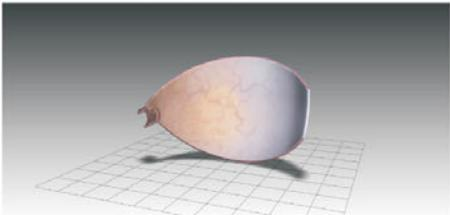

eye_sclera_slice3



eye_sclera_slice4



eye_sclera_slice5



eye_unified



eye_zonule_fibers