

Blood_Basophil



Blood_B-Lymphocyte



Blood_Eosinophil



Blood_Macrophage



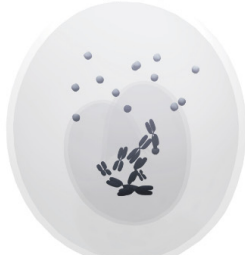

Blood_Monocyte



Blood_Neutrophil



Blood_RedBloodCell



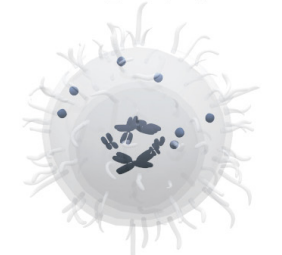

Blood_T-Lymphocyte



Bone_Osteoblast



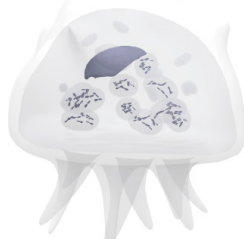

Bone_Osteoclast



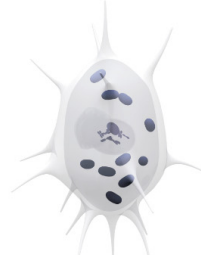

Bone_Osteocyte



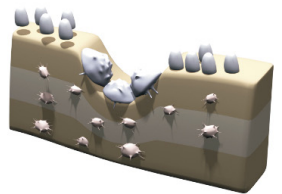

Bone_Tissue



Epithelium_ColumnarCiliated



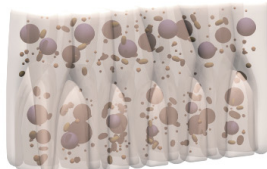

Epithelium_PseudostratifiedColumnar



Epithelium_SimpleColumnar



Epithelium_SimpleCuboidal



Epithelium_SimpleSquamous



Epithelium_StratifiedCuboidal



Epithelium_StratifiedSquamous



Epithelium_Transitional



Eye_ConeCell



Eye_RodCell



Liver_Hepatocyte



Muscle_CardiacMuscleCell



Muscle_CardiacMuscleGroupCell



Muscle_SkeletalMuscleCell



Muscle_SkeletalMuscleGroupCell



Muscle_SmoothMuscleCell



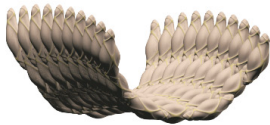

Muscle_SmoothMuscleGroupCell



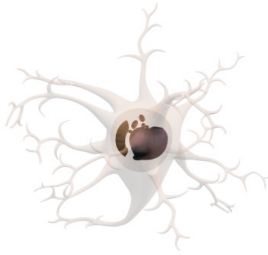

Nerve_Astrocyte



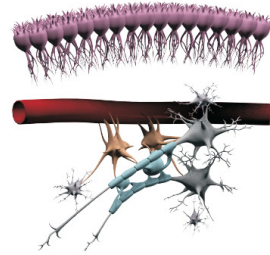

Nerve_BrainTissue



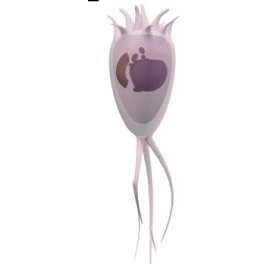

Nerve_EpendymalCell



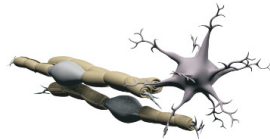

Nerve_Fiber



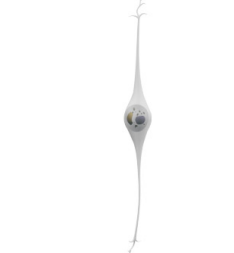

Nerve_GlialCell



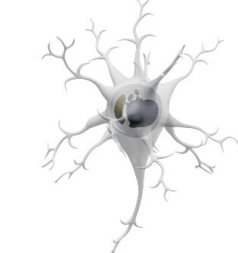

Nerve_Microglia



Nerve_Neuron



Nerve_OligodendrocyteCell



Nerve_SchwannCell



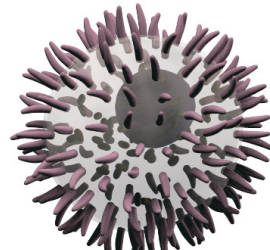

Ovum



Skin_Adipocyte



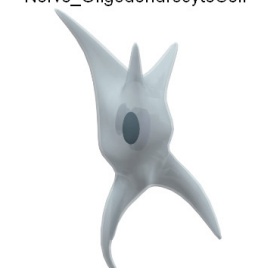

Skin_Fibroblast



Skin_KeratinizedCells



Skin_KeratinocyteBasalCell



Skin_KeratinocyteGranularCell



Skin_KeratinocyteSpinousCell



Skin_LangerhansCells



Skin_Melanocyte



Skin_MerkelCells



Skin_Section



Spermatozoon